

Case Report

Karyomegalic Interstitial Nephritis-A Rare Cause of Chronic Tubulointerstitial Nephritis

Kanishk Gupta^{1*}, Meenakshi Swain² and Swarnalata Gowrishankar²

¹Department of Pathology, GIPMER, New Delhi, India

²Department of Histopathology, Apollo Hospitals, Hyderabad, India

Abstract

Karyomegalic Interstitial Nephritis (KIN) is a rare disease, which usually presents with slowly progressive chronic kidney disease, eventually leading to end stage renal disease in early adulthood. Histological findings consist of enlarged and hyperchromatic nuclei in scattered tubular epithelial cells throughout the nephron accompanied by interstitial fibrosis around atrophic tubules. Herein, we report a case of a 24-year-old female who presented with stage 3 chronic kidney disease. Renal biopsy revealed chronic tubulointerstitial nephritis and an unusually marked karyomegaly particularly of the tubular epithelium.

Keywords: Chronic tubulointerstitial nephritis; Karyomegaly; KIN

Introduction

KIN is a rare disease characterized by chronic tubulointerstitial nephritis associated with large tubular epithelial cell nuclei. It was first described by Burry et al. [1] and subsequently named by Mihatsch et al. [2]. This disease has no known treatment and progresses to chronic kidney disease in a short span of time [2]. Extra renal manifestations are uncommon and consists of recurrent respiratory tract infections and transient elevations in liver function tests. The diagnosis has been linked to mutations in the FAN1 (FANCD2/FANCI-Associated Nuclease 1) gene, a gene involved in DNA damage response pathway [3].

***Corresponding author:** Kanishk Gupta, Department of Pathology, GIPMER, New Delhi, India, Tel: +91 7300582485; E-mail: kanishk1gupta@gmail.com

Citation: Gupta K, Swain M, Gowrishankar S (2020) Karyomegalic Interstitial Nephritis-A Rare Cause of Chronic Tubulointerstitial Nephritis. J Nephrol Renal Ther 6: 042.

Received: September 22, 2020; **Accepted:** December 24, 2020; **Published:** December 31, 2020

Copyright: © 2020 Gupta K, et al. This is an open-access article distributed under the terms of the Creative Commons Attribution License, which permits unrestricted use, distribution and reproduction in any medium, provided the original author and source are credited.

Here we report a case of a 24 year old female who presented with stage 3 CKD due to KIN.

Case Report

A 24-year-old female was referred to our nephrology department of our hospital with impaired renal function. She presented with stage 3 chronic kidney disease and had history of hematuria for 6 years. Serum creatinine was 2.5 mg/dl and 24 hr urinary protein was 1.4 g at the time of biopsy. There was no history of significant drug ingestion including exposure to mycotoxins, viral infections, environmental or agricultural toxins. Her liver enzymes were also normal.

Renal biopsy (Figures 1-5) was done to evaluate the case. There were two cores of renal tissue with 10 glomeruli. Seven glomeruli were sclerosed. The viable glomeruli were unremarkable. The tubules had a denuded lining with marked nuclear changes. There was nucleomegaly (karyomegaly), alteration of chromatin texture, hyperchromasia, nuclear pleomorphism and occasional multinucleation. There was mild tubular atrophy involving 15 to 20 % of the cortex. The interstitium had a mild lymphomononuclear infiltrate. The blood vessels showed hyalinosis. Immunofluorescence showed no immune deposits for IgG, IgM, IgA, C3, C1q, kappa and lambda. Immunohistochemistry for SV 40 and CMV were negative. The Ki-67 stain showed virtually no positive cells. A diagnosis of KIN was made.



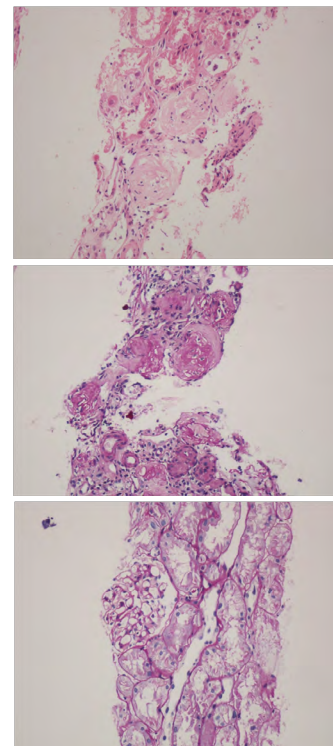

Figures (1-3): Low power view showing glomerular obsolescence, tubular atrophy and tubular epithelial cell nuclei changes (100x).



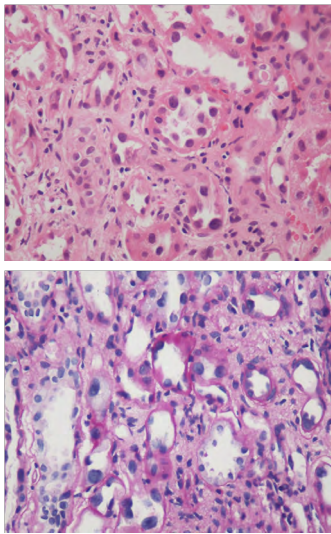

Figures (4,5): High power view showing karyomegaly, hyperchromasia and nuclear pleomorphism of tubular epithelial cell nuclei changes (400x).

Discussion

KIN is a rare cause of hereditary chronic interstitial nephritis described first time over 40 years ago. In 1974, Burry et al. [1], reported the case of a young woman dying from hepatocellular carcinoma and who displayed dysplastic nuclei in the renal epithelium. KIN term was introduced by Mihatsch et al. [2], who described 3 cases of systemic karyomegaly associated with chronic interstitial nephritis. The prevalence of KIN is less than 1% of all biopsies examined, with <50 cases reported till date in the literature. It presents at 9 to 51 years of age (median: 33 years) [4].

KIN usually presents with a slowly progressive chronic kidney disease, eventually leading to end stage renal disease at 30 to 40 years of age [4]. Patients show asymptomatic proteinuria, usually <1 g/day. More than 75% patients also show glycosuria and less than one third can present along with hematuria [5]. Extrarenal manifestations are rare. They may include recurrent respiratory tract infections and elevated liver enzymes, which were not present in our case. Case study by N. Bennani Guesbessi [6], showed a long history of recurrent respiratory tract infection episodes while the study by Ebru Uz et al. [7], showed slight elevation of liver enzymes. 50% have a family history of renal disease [4]. Karyomegalic cells have been identified in various tissues including astrocytes, schwann cells, intestinal smooth muscle, acinar cells of pancreas, Kupffer cells of liver and bile duct epithelium, though not diagnostic.

Renal biopsy shows karyomegaly in scattered tubules throughout the nephron especially in proximal tubules. Nuclei are 2 to 5 times larger than normal with hyperchromasia, and no mitotic figures. It is usually associated with global or segmental glomerulosclerosis and tubular atrophy accompanied by interstitial fibrosis in affected areas. Rarely, karyomegaly can be seen in glomerular cells and smooth muscles of blood vessels. Electron microscopy shows abnormal nuclei with expanded loose matrix and convoluted nuclear membranes. Immunohistochemistry for Ki67 and PCNA do not stain enlarged nuclei, as they are not in cell cycle. The high DNA ploidy values are indicative of increased degree of karyotypic abnormalities and are

recognized as markers of malignant potential and/or poor prognosis in a number of diseases [8]. Urine cytology shows karyomegalic cells in urine which can be misinterpreted as carcinoma. KIN can have other differential diagnoses, including viral infections detected by IHC for viral antigens, chemotherapy such as alkylating agents (ifosfamide), radiotherapy, exposure to heavy metals and mycotoxins, particularly Ochrotoxin A. The above conditions have less karyomegaly, a more restricted distribution across the nephron and a higher Ki 67 index [9].

Historically, KIN was thought to be a hereditary disorder because almost half of patients had a family history of nephropathy. It has been recently ascribed to autosomal recessive mutations in the FAN1 gene, which encodes for Fanconi anemia associated nuclease 1. Nuclease belongs to the Fanconi anemia DNA damage response pathway and is required for repair of DNA interstrand cross links [10]. FAN1 mutations are predominantly expressed in kidney, liver and neuronal cells [9]. FAN1 mutations increase susceptibility to DNA toxins [4].

In summary, KIN is a rarely seen important condition and probably underdiagnosed disorder characterized by large tubular epithelial cell nuclei. It is important to diagnose this condition, as it is a progressive disorder that causes irreversible chronic damage. KIN should always be kept as a differential diagnosis in a young patient with symptoms of renal dysfunction, active urine sediment and abnormal liver enzymes in the absence of other environmental factors associated with interstitial nephritis.

References

1. Burry AF (1974) Extreme dysplasia in renal epithelium of a young woman dying from hepatocarcinoma. *J Pathol* 113: 147-150.
2. Mihatsch MJ, Gudat F, Zollinger HU, Heierli C, Thölen H, et al. (1979) Systemic karyomegaly associated with chronic interstitial nephritis. A new disease entity? *Clin Nephrol* 12: 54-62.
3. Isnard P, Rabant M, Labaye J, Antignac C, Knebelmann B, et al. (2016) Karyomegalic interstitial nephritis: A case report and review of the literature. *Medicine (Baltimore)* 95: 3349.
4. Colvin RB, Chang AC (2019) *Diagnostic Pathology: Kidney Diseases*. Elsevier, Philadelphia, USA.
5. Monga G, Banfi G, Salvatore M, Amatruda O, Bozzola C, et al. (2006) Karyomegalic interstitial nephritis: Report of 3 new cases and review of the literature. *Clin Nephrol* 65: 349-355.
6. Bennani Guesbessi N, Karkouri M (2016) Karyomegalic interstitial nephritis. *CEN Case Rep* 5: 23-25.
7. Uz E, Bayram Y, Haltas H, Bavbek N, Kanbay M, et al. (2001) Karyomegalic tubulointerstitial nephritis: A rare cause of chronic kidney disease. *Nephrourol* 3: 201-203.
8. Vinay KS, Siddappa S (2017) Karyomegalic interstitial nephritis: A review of literature. *BAOJ Urol Nephrol* 1: 005.
9. Lachaud C, Slean M, Marchesi F, Lock C, Odell E, et al. (2016) Karyomegalic interstitial nephritis and DNA damage-induced polyploidy in Fan1 nuclease-defective knock in mice. *Genes Dev* 30: 639-644.
10. Zhou W, Otto EA, Cluckey A, Airik R, Hurd TW, et al. (2012) FAN1 mutations cause karyomegalic interstitial nephritis, linking chronic kidney failure to defective DNA damage repair. *Nat Genet* 44: 910-915.



- Advances In Industrial Biotechnology | ISSN: 2639-5665
- Advances In Microbiology Research | ISSN: 2689-694X
- Archives Of Surgery And Surgical Education | ISSN: 2689-3126
- Archives Of Urology
- Archives Of Zoological Studies | ISSN: 2640-7779
- Current Trends Medical And Biological Engineering
- International Journal Of Case Reports And Therapeutic Studies | ISSN: 2689-310X
- Journal Of Addiction & Addictive Disorders | ISSN: 2578-7276
- Journal Of Agronomy & Agricultural Science | ISSN: 2689-8292
- Journal Of AIDS Clinical Research & STDs | ISSN: 2572-7370
- Journal Of Alcoholism Drug Abuse & Substance Dependence | ISSN: 2572-9594
- Journal Of Allergy Disorders & Therapy | ISSN: 2470-749X
- Journal Of Alternative Complementary & Integrative Medicine | ISSN: 2470-7562
- Journal Of Alzheimers & Neurodegenerative Diseases | ISSN: 2572-9608
- Journal Of Anesthesia & Clinical Care | ISSN: 2378-8879
- Journal Of Angiology & Vascular Surgery | ISSN: 2572-7397
- Journal Of Animal Research & Veterinary Science | ISSN: 2639-3751
- Journal Of Aquaculture & Fisheries | ISSN: 2576-5523
- Journal Of Atmospheric & Earth Sciences | ISSN: 2689-8780
- Journal Of Biotech Research & Biochemistry
- Journal Of Brain & Neuroscience Research
- Journal Of Cancer Biology & Treatment | ISSN: 2470-7546
- Journal Of Cardiology Study & Research | ISSN: 2640-768X
- Journal Of Cell Biology & Cell Metabolism | ISSN: 2381-1943
- Journal Of Clinical Dermatology & Therapy | ISSN: 2378-8771
- Journal Of Clinical Immunology & Immunotherapy | ISSN: 2378-8844
- Journal Of Clinical Studies & Medical Case Reports | ISSN: 2378-8801
- Journal Of Community Medicine & Public Health Care | ISSN: 2381-1978
- Journal Of Cytology & Tissue Biology | ISSN: 2378-9107
- Journal Of Dairy Research & Technology | ISSN: 2688-9315
- Journal Of Dentistry Oral Health & Cosmesis | ISSN: 2473-6783
- Journal Of Diabetes & Metabolic Disorders | ISSN: 2381-201X
- Journal Of Emergency Medicine Trauma & Surgical Care | ISSN: 2378-8798
- Journal Of Environmental Science Current Research | ISSN: 2643-5020
- Journal Of Food Science & Nutrition | ISSN: 2470-1076
- Journal Of Forensic Legal & Investigative Sciences | ISSN: 2473-733X
- Journal Of Gastroenterology & Hepatology Research | ISSN: 2574-2566
- Journal Of Genetics & Genomic Sciences | ISSN: 2574-2485
- Journal Of Gerontology & Geriatric Medicine | ISSN: 2381-8662
- Journal Of Hematology Blood Transfusion & Disorders | ISSN: 2572-2999
- Journal Of Hospice & Palliative Medical Care
- Journal Of Human Endocrinology | ISSN: 2572-9640
- Journal Of Infectious & Non Infectious Diseases | ISSN: 2381-8654
- Journal Of Internal Medicine & Primary Healthcare | ISSN: 2574-2493
- Journal Of Light & Laser Current Trends
- Journal Of Medicine Study & Research | ISSN: 2639-5657
- Journal Of Modern Chemical Sciences
- Journal Of Nanotechnology Nanomedicine & Nanobiotechnology | ISSN: 2381-2044
- Journal Of Neonatology & Clinical Pediatrics | ISSN: 2378-878X
- Journal Of Nephrology & Renal Therapy | ISSN: 2473-7313
- Journal Of Non Invasive Vascular Investigation | ISSN: 2572-7400
- Journal Of Nuclear Medicine Radiology & Radiation Therapy | ISSN: 2572-7419
- Journal Of Obesity & Weight Loss | ISSN: 2473-7372
- Journal Of Ophthalmology & Clinical Research | ISSN: 2378-8887
- Journal Of Orthopedic Research & Physiotherapy | ISSN: 2381-2052
- Journal Of Otolaryngology Head & Neck Surgery | ISSN: 2573-010X
- Journal Of Pathology Clinical & Medical Research
- Journal Of Pharmacology Pharmaceutics & Pharmacovigilance | ISSN: 2639-5649
- Journal Of Physical Medicine Rehabilitation & Disabilities | ISSN: 2381-8670
- Journal Of Plant Science Current Research | ISSN: 2639-3743
- Journal Of Practical & Professional Nursing | ISSN: 2639-5681
- Journal Of Protein Research & Bioinformatics
- Journal Of Psychiatry Depression & Anxiety | ISSN: 2573-0150
- Journal Of Pulmonary Medicine & Respiratory Research | ISSN: 2573-0177
- Journal Of Reproductive Medicine Gynaecology & Obstetrics | ISSN: 2574-2574
- Journal Of Stem Cells Research Development & Therapy | ISSN: 2381-2060
- Journal Of Surgery Current Trends & Innovations | ISSN: 2578-7284
- Journal Of Toxicology Current Research | ISSN: 2639-3735
- Journal Of Translational Science And Research
- Journal Of Vaccines Research & Vaccination | ISSN: 2573-0193
- Journal Of Virology & Antivirals
- Sports Medicine And Injury Care Journal | ISSN: 2689-8829
- Trends In Anatomy & Physiology | ISSN: 2640-7752

Submit Your Manuscript: <https://www.heraldopenaccess.us/submit-manuscript>