

HSOA Journal of AIDS Clinical Research and STDs

Case Report

Case Report: An Unusual Presentation of Syphilis in a HIV Positive Patient-"Don't Forget the Bones"

Carole Khaw^{1,2*} and Mahesh Ratnayake¹

¹Adelaide Sexual Health Centre (formally Clinic 275), Infectious Diseases Unit, Royal Adelaide Hospital, Adelaide, SA, Australia

²School of Medicine, Faculty of Health and Medical Sciences, University of Adelaide, Adelaide, SA, Australia

Background

Syphilis has been classically referred to as the "great imitator" of diseases with versatile symptomatology and presentation [1]. Syphilis rates have increased in recent years particularly in men and in majority of cases, men who have sex with men (MSM).Co-infection with HIV may result in atypical manifestations and curious presentations of early acquired syphilis.

Case Report

The patient is a 56-year-old HIV positive MSM. His HIV was diagnosed in 2001 and at time of presentation, suppressed on combination antiretroviral therapy (lamivudine, raltegravir, darunavir and ritonavir). He had had good CD4 counts of over 500 cells/mm3, the latest at presentation, being 590 cells/mm3.

His General Practitioner (GP) referred him to an Ear, Nose and Throat (ENT) Physician because of a 2-month history of pain in ton-sillar area and dysphagia. This was associated with feeling unwell, frontal headaches and fever. The ENT physician noted unusual ulcerated lesions with a white exudate on the patient's tonsillar surface (unfortunately, no images were available) and was concerned regarding the possibility of a lymphoma.

*Corresponding author: Carole Khaw, Adelaide Sexual Health Centre(formally Clinic 275), Infectious Diseases Unit, Royal Adelaide Hospital, Adelaide, SA, Australia, Tel: +61 408822025; E-mail:carole.khaw@sa.gov.au; carole.khaw@adelaide.edu.au

Citation: Khaw C, Ratnayake M (2019) Case Report: An Unusual Presentation of Syphilis in a HIV Positive Patient-"Don't Forget the Bones". J AIDS Clin Res Sex Transm Dis 6: 026.

Received: November 11, 2019; Accepted: December 04, 2019; Published: December 11, 2019

Copyright: © 2019 Khaw C and Ratnayake M. This is an open-access article distributed under the terms of the Creative Commons Attribution License, which permits unrestricted use, distribution, and reproduction in any medium, provided the original author and source are credited.

A contrast CT scan of the head and neck was performed showing prominent adenoidal tissue noted at the posterior pharynx. The pharynx and larynx were otherwise normal. A large number of prominent cervical lymph nodes were seen although none were reported to be pathologically enlarged. No brain masses or any acute intracranial pathology were seen.

The ENT physician also considered biopsy of the adenoidal tissue to exclude lymphoma but this was not done. The patient also developed pain in his shins and extensor surfaces of his forearms. This had occurred over 6 weeks, about 2 weeks after commencement of his tonsillar pain and dysphagia. He also complained of discomfort in his elbows, wrists and ankles, affecting his sleep.

X-rays were performed of upper and lower limbs and these were unremarkable. Bone scans were then performed and these revealed patchy linear periosteal uptakes in the both tibia of legs, both ulnar and radius of forearms (Figures 1 and 2) suggesting radiological evidence of a periostitis.

The radiologist then reported syphilis as a possible cause of the radiological findings.

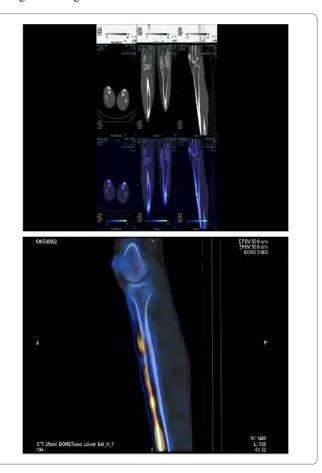

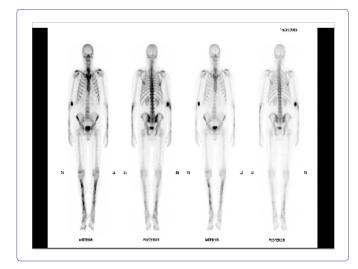

The patient's GP eventually performed syphilis serology.

The results showed that syphilis screen -Enzyme Immuno Assay (EIA) was reactive, Rapid Plasma Reagin (RPR) was 1:256 and Treponema Pallidum Particle Agglutination (TPPA) Test was reactive

His syphilis serology 6 months prior to the onset of his symptoms and signs were negative. The patient was referred to Adelaide Sexual Health Center for review and treated with a stat dose of 1.8 mg of benzathine penicillin Intramuscular injection (IMI).

He developed a Jarisch-Herxheimer reaction within 12 hours of his penicillin injection.

On review 2 weeks following treatment with penicillin, his tonsillar lesions and shin/forearm tenderness had mostly resolved. Further follow up eventually showed a greater than four-fold drop of his RPR to 1:16 at 6 months post treatment.

Discussion

Bone and joint pain are recognized findings in congenital syphilis (saber shins) BUT are far less common findings in acquired disease [2]. Bone involvement often occurs in long bones and also in the skull [2] Patients in acquired disease present with pain over bony regions.

The plain radiographs are often negative. Bone scintigraphy shows increased uptake in areas of disease involvement [2].

Syphilis and syphilitic bone disease should be considered in HIV positive patients at risk of other STIs (some MSM) presenting with orthopaedic complaints or bone lesions.

Case studies have suggested that treatment should be extended for bone involvement but there have been no extended studies validating these [1,3-6]. Our patient responded to 1 dose of 1.8g benzathine penicillin with improvement and eventual resolution of bone pain and on follow up, his RPR titers had dropped adequately. There was no need for extension of treatment. The patient's initial tonsillar lesions may have been chancres of primary syphilis or mucosal lesions of secondary syphilis. Unfortunately, no syphilis PCR was performed on the tonsillar lesions. The lesions completely resolved after 1 dose of benzathine penicillin.

Key Points

- Bone disease can represent an atypical manifestation of early acquired syphilis.
- HIV positive patients who present with orthopaedic complaints or bone lesions should be evaluated for syphilitic bone disease.
- Be on the lookout for periostitis in patients with syphilis who present with extremity pain.
- Isotope bone scans (Technetium 99m bone scintigraphy) are useful in clarifying the clinical picture and defining the extent of involvement as well as picking up early lesions.

Consent

The patient consented to this case being reported.

References

- Fabricius T, Winther C, Ewertsen C, Kemp M, Nielsen S (2013) Osteitis in the dens of axis caused by Treponema pallidum. BMC Infect Dis 13:347.
- GurlandI, Korn L, Edelman L, Walach F (2001) An Unusual Manifestation of Acquired Syphilis. Clin Infect Dis 32:667-669.
- 3. French P (2007) Syphilis. BMJ 334: 143-147.
- Chapel TA (1980) The Signs and Symptoms of Secondary Syphilis. Sex Trans Dis 7: 161-164.
- Pleimes M, Hartschuh W, Kutzner H, Enk AH, Hartmann M (2009) Malignant Syphilis with Ocular Involvement and Organism-Depleted Lesions. Clin Infect Dis 48: 83-85.
- Zetola N, Engleman J, Jensen T, Klausner J (2007) Syphilis in the United States: An Update for Clinicians With an Emphasis on HIV Coinfection. Mayo Clin Proc82: 1091-1102.



Journal of Anesthesia & Clinical Care Journal of Genetics & Genomic Sciences

Journal of Addiction & Addictive Disorders Journal of Hematology, Blood Transfusion & Disorders

Advances in Microbiology Research Journal of Human Endocrinology

Advances in Industrial Biotechnology Journal of Hospice & Palliative Medical Care

Journal of Agronomy & Agricultural Science Journal of Internal Medicine & Primary Healthcare

Journal of AIDS Clinical Research & STDs Journal of Infectious & Non Infectious Diseases

Journal of Alcoholism, Drug Abuse & Substance Dependence Journal of Light & Laser: Current Trends

Journal of Allergy Disorders & Therapy Journal of Modern Chemical Sciences

Journal of Alternative, Complementary & Integrative Medicine Journal of Medicine: Study & Research

Journal of Alzheimer's & Neurodegenerative Diseases Journal of Nanotechnology: Nanomedicine & Nanobiotechnology

Journal of Angiology & Vascular Surgery Journal of Neonatology & Clinical Pediatrics

Journal of Animal Research & Veterinary Science Journal of Nephrology & Renal Therapy

Archives of Zoological Studies Journal of Non Invasive Vascular Investigation

Archives of Urology Journal of Nuclear Medicine, Radiology & Radiation Therapy

Journal of Orthopedic Research & Physiotherapy

Journal of Stem Cells Research, Development & Therapy

Journal of Atmospheric & Earth-Sciences Journal of Obesity & Weight Loss

Journal of Aquaculture & Fisheries

Journal of Community Medicine & Public Health Care

Journal of Biotech Research & Biochemistry Journal of Otolaryngology, Head & Neck Surgery

Journal of Brain & Neuroscience Research Journal of Protein Research & Bioinformatics

Journal of Cancer Biology & Treatment Journal of Pathology Clinical & Medical Research

Journal of Cardiology: Study & Research Journal of Pharmacology, Pharmaceutics & Pharmacovigilance

Journal of Cell Biology & Cell Metabolism Journal of Physical Medicine, Rehabilitation & Disabilities

Journal of Clinical Dermatology & Therapy Journal of Plant Science: Current Research Journal of Clinical Immunology & Immunotherapy Journal of Psychiatry, Depression & Anxiety

Journal of Clinical Studies & Medical Case Reports Journal of Pulmonary Medicine & Respiratory Research

Journal of Practical & Professional Nursing Current Trends: Medical & Biological Engineering

Journal of Reproductive Medicine, Gynaecology & Obstetrics Journal of Cytology & Tissue Biology

Journal of Dentistry: Oral Health & Cosmesis

Journal of Surgery: Current Trends & Innovations

Journal of Diabetes & Metabolic Disorders Journal of Toxicology: Current Research

Journal of Dairy Research & Technology Journal of Translational Science and Research

Journal of Emergency Medicine Trauma & Surgical Care Trends in Anatomy & Physiology

Journal of Environmental Science: Current Research Journal of Vaccines Research & Vaccination

Journal of Food Science & Nutrition Journal of Virology & Antivirals

Journal of Forensic, Legal & Investigative Sciences Archives of Surgery and Surgical Education Journal of Gastroenterology & Hepatology Research Sports Medicine and Injury Care Journal

Journal of Gerontology & Geriatric Medicine International Journal of Case Reports and Therapeutic Studies

Submit Your Manuscript: http://www.heraldopenaccess.us/Online-Submission.php